

Module 5 L09

Vertebral Column: Lumbar and Sacrum Vertebrae

Dr. Lisa Brinn

lbrinn@fiu.edu

9. Lumbar Vertebrae



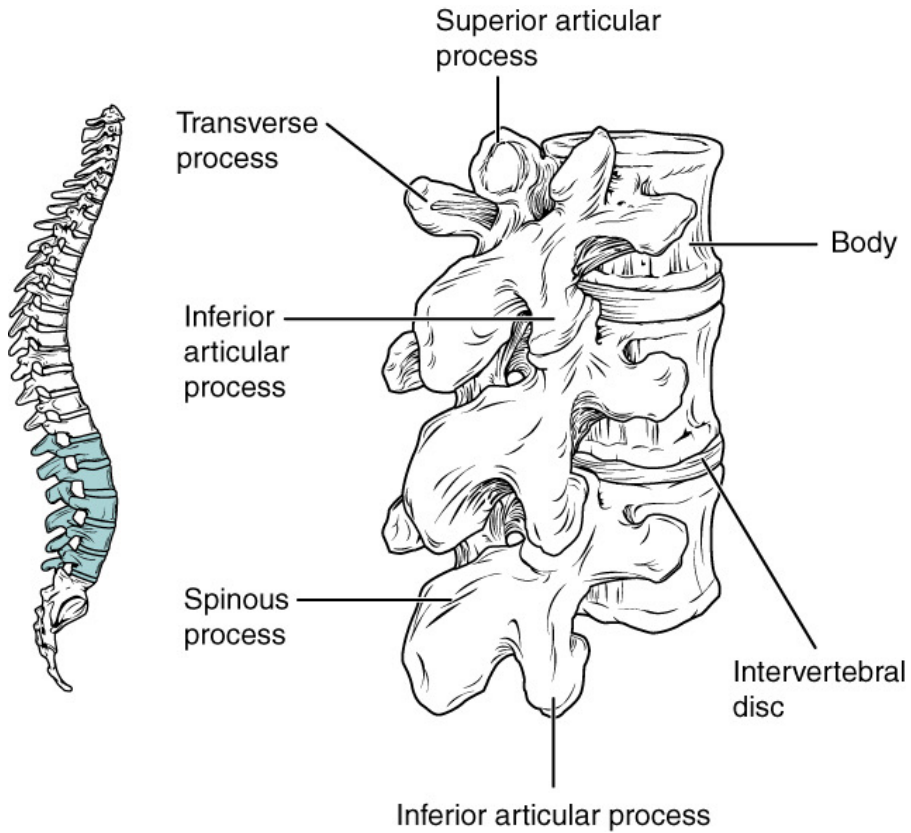

LATERAL



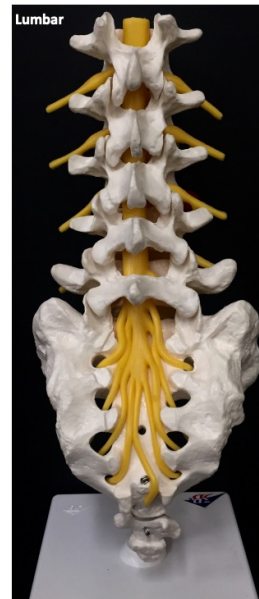

POSTERIOR



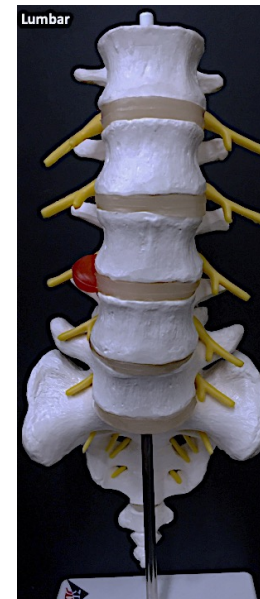

ANTERIOR



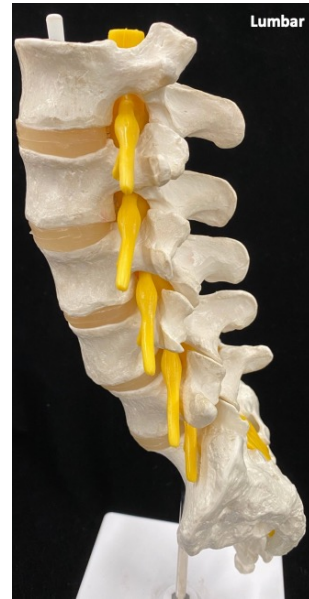

LATERAL



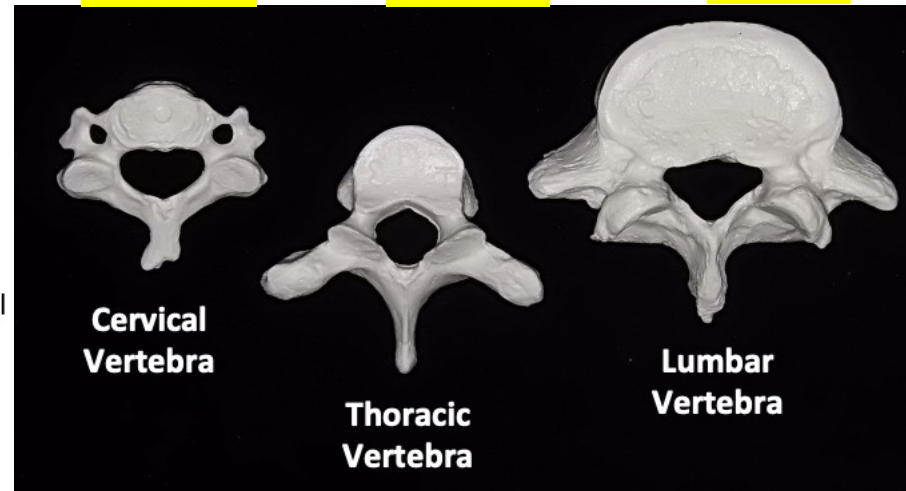

POSTEROINFERIOR

Sacrum and Coccyx



ANTERIOR



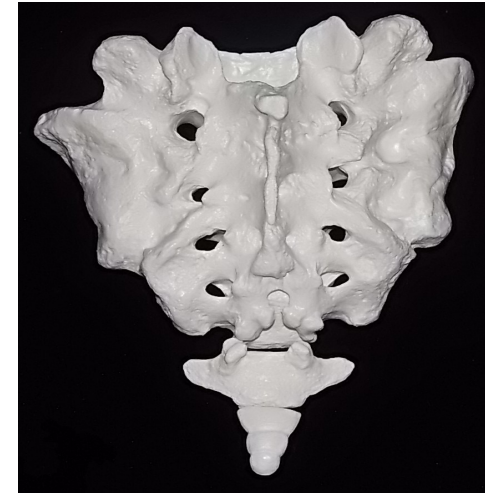

POSTERIOR



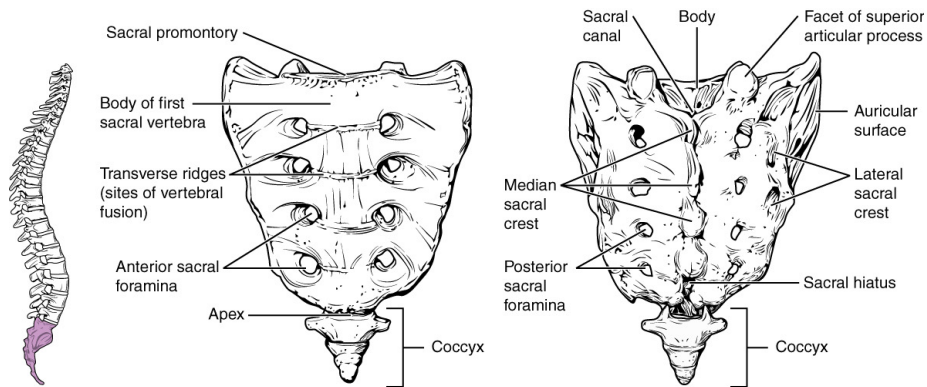

ANTERIOR

POSTERIOR

